spontaneous abortion

NO

V1.0. 20-June-2023 | Diss. level: Public



FIGURE 5. 1 PICTORIAL ALGORITHM FOR 1st TRIMESTER SPONTANEOUS ABORTION

Is there

certainty

A2 - Transvaginal ultrasound (TVUS) that shows crown-rump length >7 mm and no visible heartbeat OR

- A3- TVUS shows crown-rump length >15 mm and no visible heartbeat OR
- A4. US shows mean gestational sac diameter >25mm and no visible embryo or yolk sac OR
- A5. US shows mean gestational sac diameter >25mm and no visible embryo

certainty

A6. 2nd TVUS done > 7 days after a 1st US confirms diagnosis of non-viable pregnancy OR

A7. 2nd transabdominal ultrasound (TAUS) done > 14 days after a

1st US confirms diagnosis of non-viable pregnancy OR

A8. Absence of embryo with heartbeat >2 weeks after TAUS showed a gestational sac without a yolk sac OR

A9. Absence of embryo with heartbeat >11 days after TVUS showed a gestational sac with a volk sac

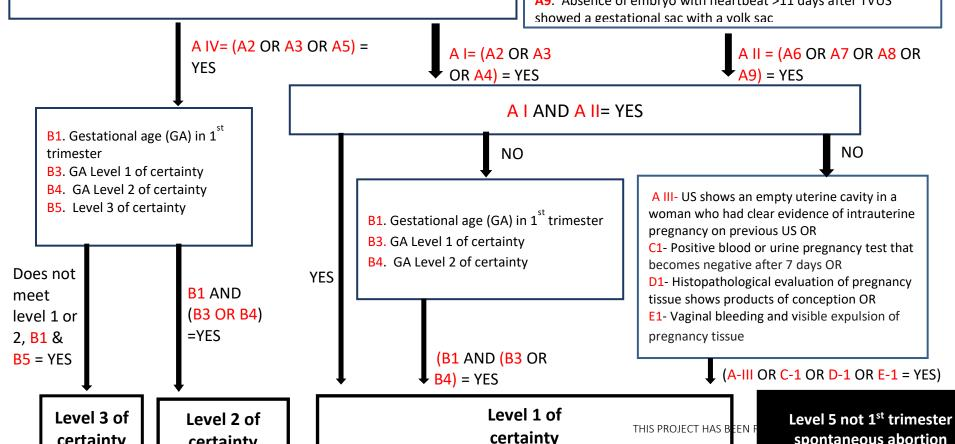

FIGURE 5. 2 PICTORIAL ALGORITHM FOR 2nd TRIMESTER SPONTANEOUS ABORTION

